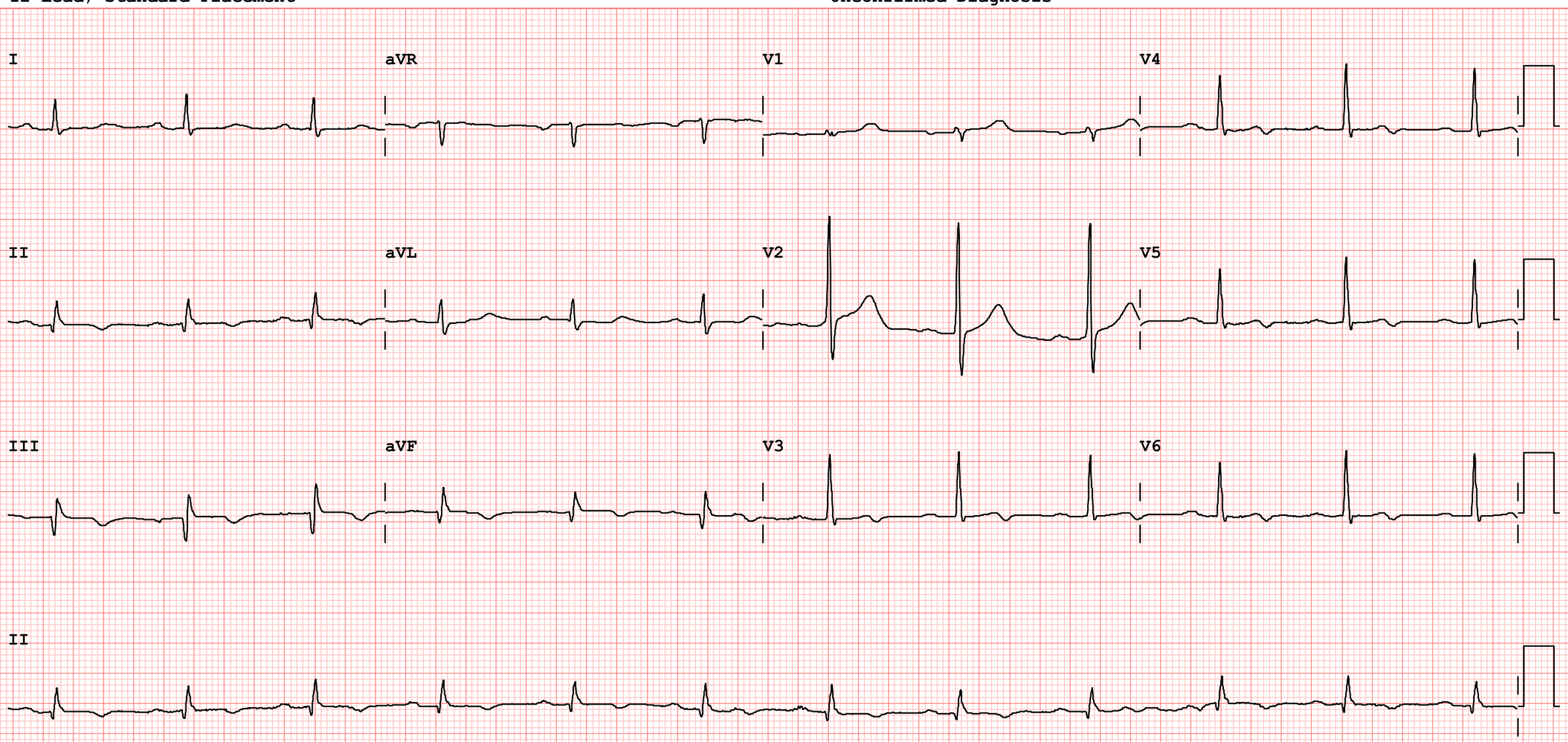
PULLA IMMANUEL 28/06/2024 17:05:42

71 Years Male SRINIVASA HEART CENTRE,HNK,WGL.

Rate	70	. SINUS RHYTHM	normal P axis, V-rate 50- 99
RR	857	. BORDERLINE PROLONGED PR INTERVAL	PR >212, V-rate 50- 90
PR	217	. INFEROPOSTERIOR INFARCT, AGE INDETERMINATE	Q II-aVF & prom R T, V1-V3
QRSD	96	. LATERAL LEADS ARE ALSO INVOLVED	lat Q or ST-T abnormalities
QT	437		
QTcB	472		
QTcF	460		
--AXIS--			
P	4		
QRS	33		
T	-56		

- ABNORMAL ECG -

12 Lead; Standard Placement Unconfirmed Diagnosis



Device: Speed: 25 mm/sec Limb: 10 mm/mV Chest: 10.0 mm/mV F 60~ 0.15-150 Hz 100B CL P?